

OlecraNail[®]

Case Presentation

Lisa L. Lattanza, M.D.
Assistant Professor, Orthopaedic Surgery
Chief, Elbow Reconstructive Service
University of California, San Francisco
San Francisco, California



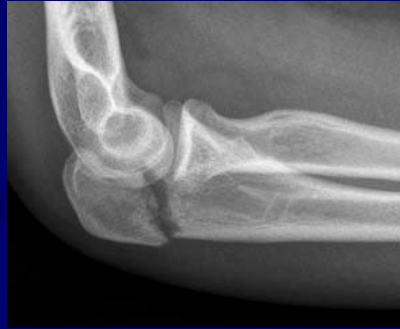

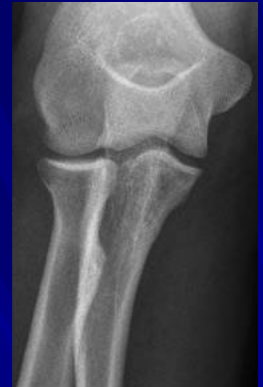

28 year old male presents with a simple, transverse fracture following a fall.

*"It's not only low-profile,
it's no profile."*

- Lisa Lattanza, M.D.



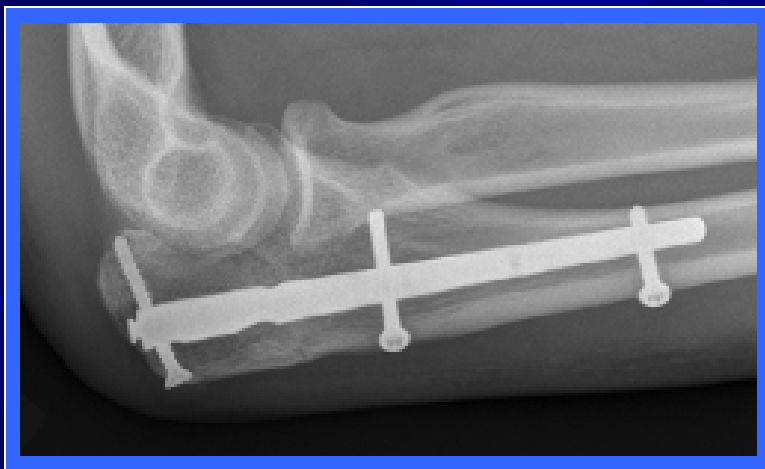

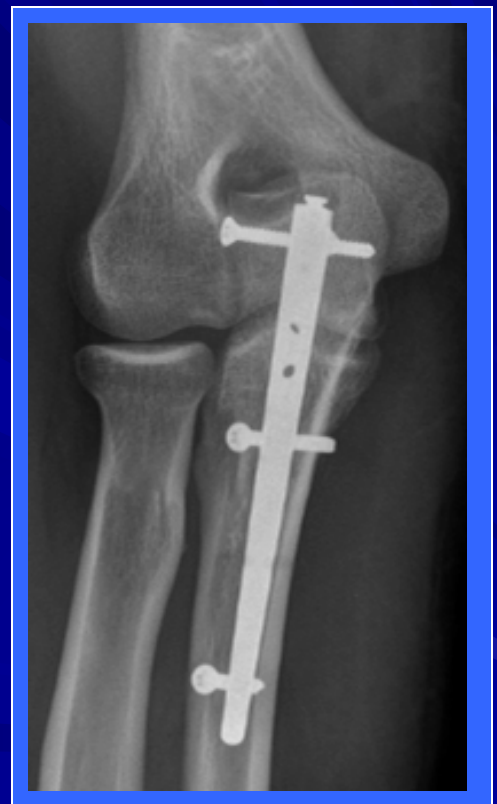

Stronger • Faster • Better

Phone: (877) 87-MYLAD
www.myladortho.com